

Branching Patterns of Human Coronary Vasculature and its Clinical Importance – Cadaveric Study

Babu Rao Sake¹, G. Geetha Vani², S. Lokanadham^{1*}

¹Associate Professor, Department of Anatomy, Santhiram Medical College and Hospital, Nandyal, Andhrapradesh-518501, India

²Assistant Professor, Department of Physiology, Santhiram Medical College and Hospital, Nandyal, Andhrapradesh-518501, India

DOI: [10.36348/sijap.2020.v03i09.005](https://doi.org/10.36348/sijap.2020.v03i09.005)

| Received: 19.08.2020 | Accepted: 26.08.2020 | Published: 30.08.2020

*Corresponding author: Dr. Sadhu Lokanadham

Abstract

Background: Coronary arteries and their variation in branching patterns have a significant role in cardiac deaths in recent years. **Aim:** To study the branching patterns of the human coronary arteries and their clinical importance. **Materials and Methods:** A total of 40 Human heart specimens were collected from the Department of anatomy, Santhiram Medical College, Nandyal to study the branching patterns of human coronary arteries and their clinical importance. The variations in branching patterns like Trifurcation, Quadrifurcation of the coronary arteries were noted in the present study. **Results:** The termination of left coronary artery showed a branching pattern as bifurcation in 29 (72.5%) specimens, Trifurcation in 6(15%), Quadrifurcation in 5(12.5%) out of 40 specimens in our study. We observed 28% of the variations in branching patterns of left coronary artery, whereas right coronary artery branching pattern was normal in the present study. **Conclusion:** Various branching patterns of coronary arteries should be acknowledged during the catheterization for coronary angiography.

Keywords: Coronary arteries, specimens, anatomy, coronary angiography.

Copyright @ 2020: This is an open-access article distributed under the terms of the Creative Commons Attribution license which permits unrestricted use, distribution, and reproduction in any medium for non-commercial use (NonCommercial, or CC-BY-NC) provided the original author and source are credited.

INTRODUCTION

The heart is supplied by two coronary arteries, a right and a left one. Right coronary artery originates from the anterior aortic sinus at the root of the ascending aorta and left coronary artery from the left posterior aortic sinus at the root of the ascending aorta. Variant cardiac anatomy has great importance to understand and manage cardiac diseases [1]. The main trunk of left coronary artery terminates into a left anterior descending artery (LAD) and Left Circumflex artery (LCx) [2]. Branching pattern of left coronary artery is important in determining the complexity and effects of arterial occlusive disease, in haemodynamics, procedures of handling cardiac trauma, their implication in heart surgery, proper interpretation of coronary angiography, surgical myocardial revascularization, and Interventional cardiac procedures [3, 4]. The present study was aimed to study the branching patterns of the human coronary arteries and their clinical importance in Kurnool population.

MATERIALS AND METHODS

A total of 40 Human heart specimens were collected from the Department of anatomy, Santhiram

Medical College, Nandyal to study the branching patterns of human coronary arteries and their clinical importance. We dissected the thoracic cavity to explore the middle mediastinum and removed the pericardium along with a heart with a small portion of ascending of aorta. All the heart specimens were cleaned for free of clots and the branches of the coronary arteries were dissected from the coronary Ostia to their distal course up to the possible extent of the arteries. Both the coronary arteries were dissected till their terminal branches and noted the variation in the branching patterns of both the coronary arteries. The variations in branching patterns like Trifurcation, Quadrifurcation of the coronary arteries were noted in the present study.

RESULTS

We observed normal branching pattern of right coronary artery in all the heart specimens in the present study. The right coronary artery arose from the anterior aortic sinus and the left coronary artery in all the specimens arose from the left posterior aortic sinus of ascending aorta in all the specimens (Figure-1). The left coronary artery terminates, usually as bifurcation into the left anterior descending (LAD) and left circumflex artery (LCx) (Figure-2). In Trifurcation, we observed

one intermediate ramus branch along with LAD and LCx originating from the main trunk of left coronary artery (Figure-3). Two intermediate ramus branches along with LAD branch and LCx branches observed in our study considered as Quadrifurcation of left coronary artery (Figure-4). The termination of left coronary artery showed variation in branching pattern as Bifurcation in 29 (72.5%), Trifurcation in 6(15%),

Quadrifurcation in 5(12.5%) out of 40 specimens in our study. The incidence of bifurcation was more in our study when compared to Tri and Quadrifurcation of left coronary artery. We observed 28% of the variations in branching patterns of left coronary artery, whereas right coronary artery branching pattern was normal in the present study.

Table-1: Incidence of branching patterns of coronary arteries

Pattern	Left Coronary Artery (LCA)	Right Coronary Artery (RCA)
Bifurcation	29 (72.5%)	Normal Pattern was observed
Trifurcation	6(15%)	
Quadrifurcation	5(12.5%)	
Total	40	40

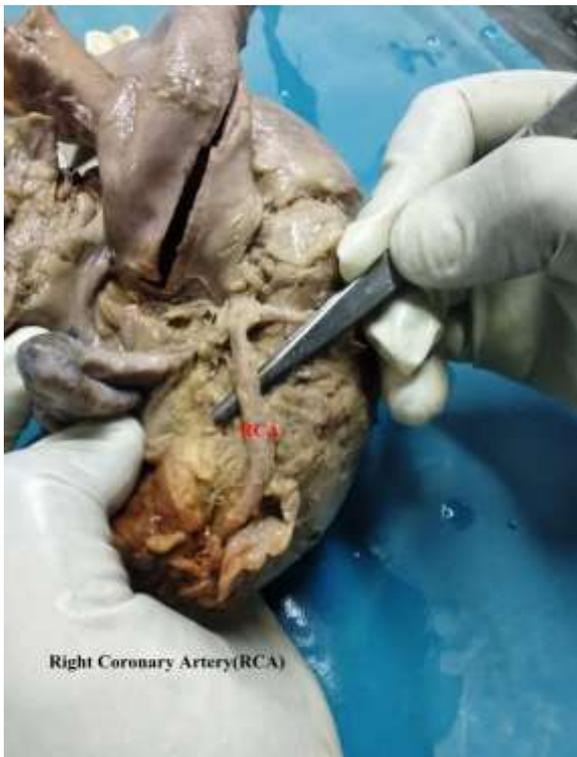

Fig-1: Normal branching pattern of Right Coronary artery (RCA)



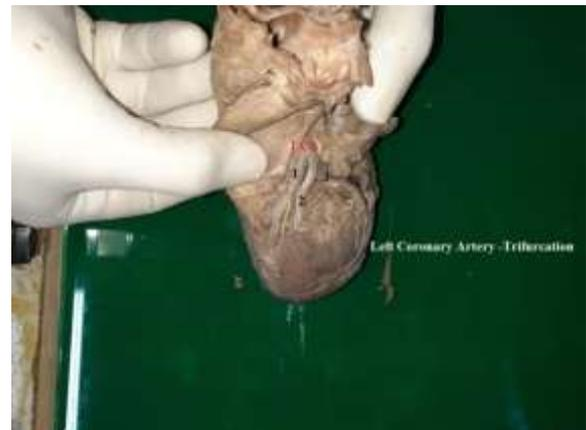

Fig-3: Left Coronary Artery with Trifurcation (1-Left Anterior Descending artery; 2- Intermediate branch; 3-Left Circumflex artery)



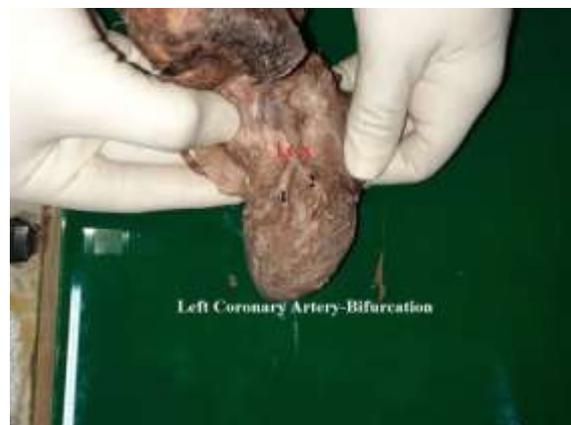

Fig-2: Left coronary artery with Bifurcation (1-Left Anterior Descending artery; 2-Left Circumflex artery)



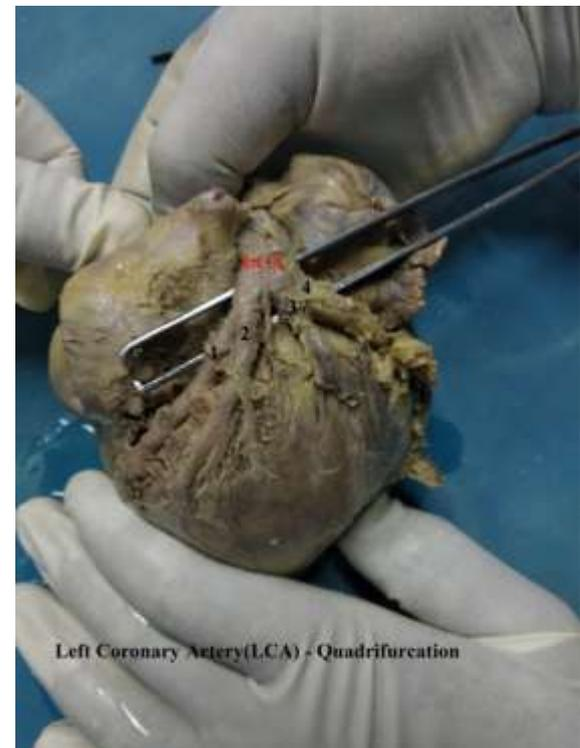

Fig-4: Left Coronary Artery with Trifurcation (1-Left Anterior Descending artery; 2- Intermediate branch; 3-Intermediate branch; 4-Left Circumflex artery)

DISCUSSION

Anomalies of coronary arteries are congenital alterations in the course and structure of the coronary arteries [5, 6]. The varying patterns of coronary arteries due to disturbances in usual regression of vascular sprouts from the network of vessels in the interventricular and atrioventricular grooves during early development [7-9]. The additional arteries are functionally important because of their potential to supply a significant territory of the myocardium. In such cases, they constitute an important source of collateral circulation in case of occlusion of LAD or LCX [10]. The high frequency of additional arteries implies that catheterization of LCA is more complicated and since their presence alters the angle of bifurcation they increase vulnerability to atherosclerosis [11]. The incidence of the branching pattern in the left coronary artery like Bifurcation, Trifurcation and Quadrifurcation is higher when compared with previous literatures mentioned in the Indian population. We have not found penta-furcation of left coronary artery and no variations related to right coronary artery in the present study. The Left coronary artery is more prone to variations in the branching pattern and the incidence of the present study was in agreement with previous literature [12, 13]. The variations in the present study may be due to embryological malformations, but the knowledge of such variations is important to surgeons before planning a heart surgery.

CONCLUSION

Various branching patterns of coronary arteries should be acknowledged during the catheterization for coronary angiography.

ACKNOWLEDGEMENT

The authors are also grateful to authors, editors and publishers of all those articles, journals and books from where the literature for this article has been reviewed and discussed.

Conflict of Interest: NIL

REFERENCES

- Dombe, D. D., Anitha, T., Giri, P. A., Dombe, S. D., & Ambiye, M. V. (2012). Clinically relevant morphometric analysis of left coronary artery. *Int J Biol Med Res*, 3(1), 1327-30.
- Ballesteros, L. E., & Ramirez, L. M. (2008). Morphological expression of the left coronary artery: a direct anatomical study. *Folia morphologica*, 67(2), 135-142.
- Kalpna, R. (2003). A study on principal branches of coronary arteries in humans. *J Anat Soc India*, 52(2), 137-40.
- Standring, S. (2008). *Gray's Anatomy. The Anatomical Basis of clinical Practice*. 40th Ed. New York: Churchill Livingstone; 995-1027.
- Sekhri, T., Kanwar, R. S., Wilfred, R., Chugh, P., Chhillar, M., Aggarwal, R., ... & Singh, S. (2014). Prevalence of risk factors for coronary artery disease in an urban Indian population. *BMJ open*, 4(12), 4:5346.
- Bhutto, M. G., Lokesh, M. R., Shah, S. K. D., Afroze, M. K. H., Ghouse, P., & Abhilash, D. (2017). Association between lipid profile and silent coronary artery disease in south indian patients with type 2 diabetes mellitus. *International Journal of Advances in Medicine*, 4(1):6-9.
- Ogden, J. (1968). The origin of coronary arteries. *Circulation*. 38(6):150.
- Larsen, W. J. (1983). Development of Vasculature. In: *Larsen Human Embryology*. Churchill Livingstone, New York, Edinburgh. Chapter-7, pp 191.
- Kulkarni, J. P., & Mehta, L. (2012). Study of angiographic anatomy of right coronary artery. *JDMS*. 2: 39-41.
- Reig, J., & Petit, M. (2004). Main trunk of the left coronary artery: anatomic study of the parameters of clinical interest. *Clinical Anatomy: The Official Journal of the American Association of Clinical Anatomists and the British Association of Clinical Anatomists*, 17(1), 6-13.
- Furuichi, S., Sangiorgi, G. M., Pallosi, A., Godino, C., Airolidi, F., Montorfano, M., ... & Colombo, A. (2007). Drug-eluting stent implantation in coronary trifurcation lesions. *Journal of Invasive Cardiology*, 19(4), 157-162.
- Lakshmiprabha, S., Afroze, K. H., Ramesh, P., Asha, K. R., Shivaleela, C., & Anupama, D. (2018). Variations in the anatomical and branching pattern of the left coronary artery: a cadaveric study. *Int. J. Res. Med. Sci*, 6(4), 1235-1240.
- Dharmendra, P., Takkalapalli, A., Madan, S., & Londhe, P. (2013). Clinical significant anatomical variation of left coronary artery in human cadaveric hearts. *Int J Curr Res Rev*. 5(12):39-43.